

Supplementary material has been published as submitted. It has not been copyedited or typeset by Scandinavian Journal of Urology.

Figure S1. Histology image of a liver metastasis stained with H&E (2A), alongside a CD117 immunohistochemistry stain of the same sample (2B).

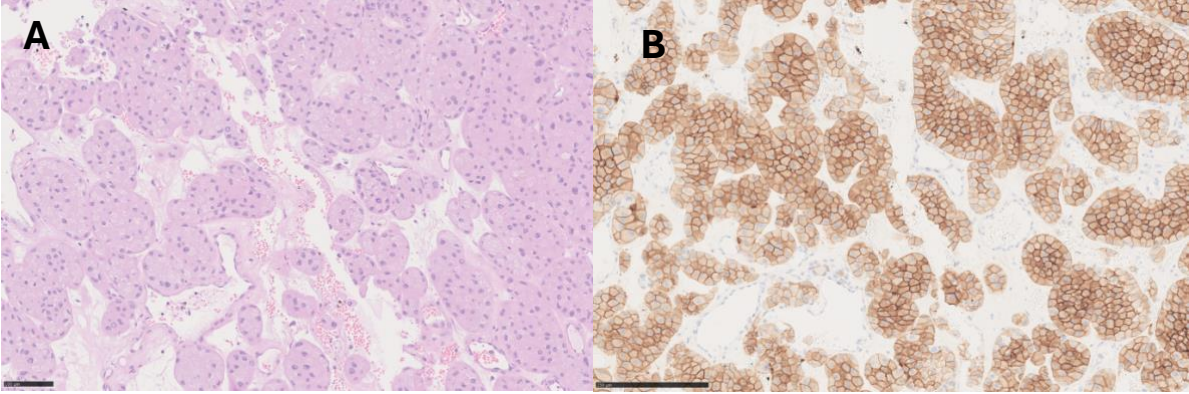

Figure S2: Primary CT-scan showing left sided renal tumors (white arrow) which were solid sharply demarcated heterogeneously enhancing suggestive for renal oncocytoma.

