

2. Berti E, Tomasini D, Vermeer MH, Meijer CJ, Alessi E, Willemze R. Primary cutaneous CD8-positive epidermotropic cytotoxic T-cell lymphomas. *Am J Pathol* 1999; 155: 483–492.
3. Santucci M, Pimpinelli N, Massi D, Kadin ME, Meijer CJLM, Muller-Hermelink HK, et al. Cytotoxic/natural killer cell cutaneous lymphomas: a clinicopathological study of 48 cases from the EORTC cutaneous lymphoma study group. *Blood* 2002; in press.
4. Krenacs L, Wellmann A, Sorbara L, Himmelmann AW, Bagdi E, Jaffe ES, et al. Cytotoxic cell antigen in anaplastic large cell lymphomas of T- and null-cell type and Hodgkin's disease: evidence for distinct cellular origin. *Blood* 1997; 89: 980–989.
5. Zinzani PL, Baliva G, Magagnoli M, Bendandi M, Modugno G, Gherlinzoni F, et al. Gemcitabine treatment in pretreated cutaneous T-cell lymphoma: experience in 44 patients. *J Clin Oncol* 2000; 18: 2603–2606.
6. Haghighi B, Smoller BR, LeBoit PE, Warnke RA, Sander CA, Kohler S. Pagetoid reticulosis (Woringer-Kolopp disease): an immunophenotypic, molecular, and clinicopathologic study. *Mol Pathol* 2000; 13: 502–510.
7. Mielke V, Wolff HH, Winzer M, Sterry W. Localized and disseminated pagetoid reticulosis: diagnostic immunophenotypical findings. *Arch Dermatol* 1989; 125: 402–406.
8. Berti E, Cerri A, Cavicchini S, Delia G, Soligo D, Alessi E, et al. Primary cutaneous gamma/delta T-cell lymphoma presenting as disseminated pagetoid reticulosis. *J Invest Dermatol* 1991; 96: 718–723.
9. Ralfkiaer E, Thomsen K, Agdal N, Hou-Jensen K, Wantzin GL. The development of a Ki-1-positive large cell non-Hodgkin's lymphoma in pagetoid reticulosis. *Acta Derm Venereol* 1989; 69: 206–211.
10. Luther H, Bacharach-Buhles M, Schultz-Ehrenburg U, Altmeyer P. Pagetoide retikuloze von typ Ketron-Goodman. *Hautarzt* 1989; 40: 530–535.
11. Lacour JP, Juhlin L, El Baze P, Barety M, Ortonne JP. Disseminated pagetoid reticulosis associated with mycosis fungoides: immunomorphologic study. *J Am Acad Dermatol* 1986; 5: 898–901.
12. Bukulmez G, Atakan N, Taskin M, Bilezikci B, Uner A. Disseminated pagetoid reticulosis: plaques and tumoral lesions occurring simultaneously in the same patient. *J Eur Acad Dermatol Venereol* 2001; 15: 59–61.
13. Slater D, Goepel J, Walker A, Corbett P. Lymphocyte subsets in pagetoid reticulosis. *Br J Dermatol* 1984; 11: 244–246.
14. Woringer FR, Kolopp P. Lésion érythémato-squameuse polycyclique de l'avant-bras évoluant depuis 6 ans chez un garçonnet de 13 ans: histologiquement infiltrat intra-épidermique d'apparence tumorale. *Ann Dermatol Syph* 1939; 10: 945–948.
15. Willemze R, Kerl H, Sterry W, Berti E, Cerroni L, Chimenti S, et al. EORTC classification for primary cutaneous lymphomas: a proposal from the cutaneous lymphoma study group of the European Organization for Research and Treatment of Cancer. *Blood* 1997; 90: 354–371.

Eosinophilic Pustular Folliculitis Induced by Allopurinol and Timepidium Bromide

Hideki Maejima¹, Hideki Mukai² and Eto Hikaru¹

¹Department of Dermatology, St. Luke's International Hospital, 9-1 Akashi-cho, Chuo-ku Tokyo, Japan 104-8560, and the

²Division of Dermatology, Yokohama Rosai Hospital, Yokohama, Japan. E-mail hidemae@luke.or.jp

Accepted April 22, 2002.

Sir,

We describe a woman with numerous papules and pustules on her face and upper trunk induced by allopurinol and timepidium bromide. The histopathology showed the destruction of hair follicles and the infiltration of eosinophils, which we diagnosed as eosinophilic pustular folliculitis.

CASE REPORT

A 57-year-old Japanese woman was treated with oral allopurinol and timepidium bromide for ureterolith since April 1998. One month later, she presented with an eruption on her face, followed by numerous rice-sized papules and pustules on her face and upper trunk, a fever and bilateral cervical lymphadenopathy were also present (Fig. 1). The woman visited our hospital for examination in June 1998. Laboratory studies revealed eosinophilia (white blood cell, 7,400/mm³; eosinophile, 25%, 1,850/mm³), mild liver dysfunction (glutamic oxaloacetic transaminase, 36 IU/ml; glutamic pyru-



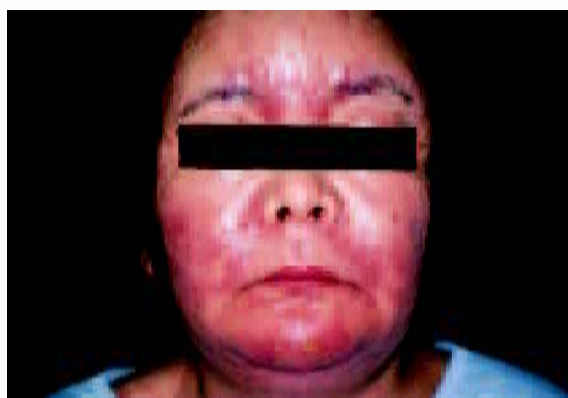

Fig. 1. Clinical findings at first examination: numerous papules and pustules on the patient's face.

vic transaminase, 65 IU/ml; gamma-glutamyl-trans-peptidase, 159 IU/ml; alkaline phosphatase, 436 IU/ml) and a strong inflammatory reaction (C-reactive protein, 8.3 mg/dl). No elevations were found in her serum viral titers (human herpes simplex virus, Epstein-Barr virus

and cytomegalovirus), and bacterial cultures from the pustules on her face and tonsils were negative.

Since we suspected a drug complication, allopurinol and timepidium bromide were discontinued, and oral prednisolone (30 mg) was administered for 3 days. Despite the treatment, the skin lesions disseminated, and numerous papules were seen merging on the erythema. The patient's liver function continued to worsen and it was decided to treat her using steroid semi-pulse therapy (methylprednisolone sodium succinate, 500 mg over 3 days, i.v.). After this treatment, the patient's condition improved. The pustules and erythema began to disappear from the center, causing an annular erythema with scales. Skin biopsy specimens from her face showed the dense infiltration of numerous eosinophils to the hair follicles. No mucin deposits around the hair follicles were observed, but severe infiltrations consisting of eosinophils, lymphocytes and plasma cells were seen around the capillaries in the middle dermis (Fig. 2). These histopathological findings led us to suspect that the patient was suffering from drug-induced eosinophilic pustular folliculitis. Six months later, after obtaining negative results for a patch test, scratch test and lymphocyte-stimulating test using allopurinol and timepidium bromide, we performed an oral provocation test, starting with 1/10 of the therapeutic dose of each drug and increasing to 1/5 of the dose, half the dose and a single dose, or until skin eruptions appeared. After taking half the therapeutic dose of allopurinol, numerous follicular papules appeared on her face, chest and arm. The patient also developed eosinophilia (eosinophils increased from $540/\text{mm}^3$ to $1260/\text{mm}^3$), but there were no other symptoms. The addition of a single therapeutic dose of timepidium bromide produced half rice-sized follicular papules on her leg in addition to eosinophilia (eosinophils increased from $540/\text{mm}^3$ to $912/\text{mm}^3$), but no other symptoms. We therefore diagnosed her disease as eosinophilic pustular folliculitis induced by a combination of allopurinol and timepidium bromide.

DISCUSSION

Allopurinol has been shown to diminish serum uric acid levels by interfering with the conversion of hypoxanthine to xanthine and of xanthine to uric acid (1). Allopurinol is known to cause severe drug-induced eruptions, erythroderma and Stevens-Johnson's syndrome along with eosinophilia, liver and renal malfunctions. Allergy induced by allopurinol is known as the "allopurinol hypersensitivity syndrome" (2). Allopurinol has also been shown to interact with ampicillin and warfarin (3). Drug eruptions induced by allopurinol tend to persist for a long period and can be exacerbated even after the discontinuation of the drug (4). Oral timepidium bromide, an antispastic and lenitive drug with an anticholinergic action, is used for the treatment of gastric ulcers,

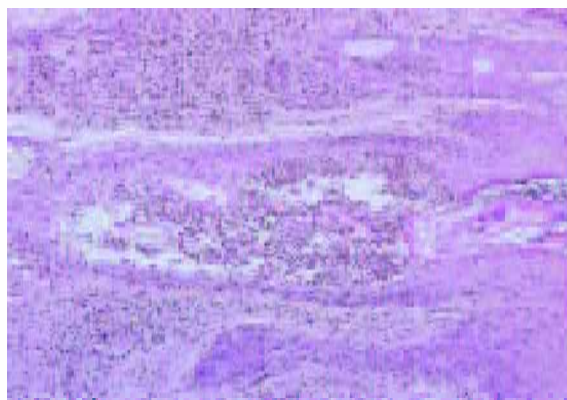

Fig. 2. Skin biopsy specimen; Hair follicles were infiltrated by numerous eosinophils.

cholecystitis and ureteroliths. The differential diagnoses of our case included infectious folliculitis, acute generalized pustular bacterid, miliaria crystallina with pustules, psoriasis pustulosa, eosinophilic pustular folliculitis, acneiform drug eruption and drug-induced acute generalized exanthematous pustulosis. The clinical features of our case are essentially similar to those of acute generalized exanthematous pustulosis, but the histopathological features are different. Acute generalized exanthematous pustulosis is characterized by subcorneal pustules with numerous neutrophil infiltrations (5). A case of eosinophilic pustular folliculitis induced by a patch test with indeloxazine hydrochloride has been reported (6). Mizoguchi et al. reported a case of acute generalized exanthematous pustulosis with eosinophilic pustular folliculitis induced by carbamazepine (7).

REFERENCES

1. Rundles RW, Wyngarden JB, Hitchings GH, Ellison B, Silberman HR. Effects of a xanthine oxidase inhibitor on thiopurine metabolism, hyperuricemia and gout. *Trans Assoc Am Physicians* 1963; 76: 126–140.
2. Mills RM. Severe hypersensitivity reactions associated with allopurinol. *JAMA* 1971; 216: 799–802.
3. Boston Collaborative Drug Surveillance. Excess of ampicillin rashes associated with allopurinol and hyperuricemia. *N Engl J Med* 1972; 286: 505–507.
4. Vesell ES, Passananti GT, Greene FE. Impairment of drug metabolism in man by allopurinol and nortriptyline. *N Engl J Med* 1970; 283: 1483–1488.
5. Beylot C, Bioulac P, Doutre MS. Pustuloses exanthématiques aigues généralisées. *Ann Dermatol Venerol* 1980; 107: 37–48.
6. Kimura K, Ezoe K, Yokozeki H, Katayama I, Nishioka K. A case of eosinophilic pustular folliculitis (Ofuji's disease) induced by patch tests with indeloxazine hydrochloride. *J Dermatol (Tokyo)* 1996; 23: 479–483.
7. Mizoguchi S, Hoizumi H, Higashi Y, Shimada S, Setoyama M, Kanzaki T, et al. A case of acute generalized exanthematous pustulosis induced by carbamazepine which showed eosinophilic pustular folliculitis in histopathological findings. *Nishinihon J Dermatology (Japan)* 2000; 62: 123.