

Supplementary material has been published as submitted. It has not been copyedited, or typeset by Acta Dermato-Venereologica

Before treatment

**Skin lesions on the face
(Heliotrope sign)**



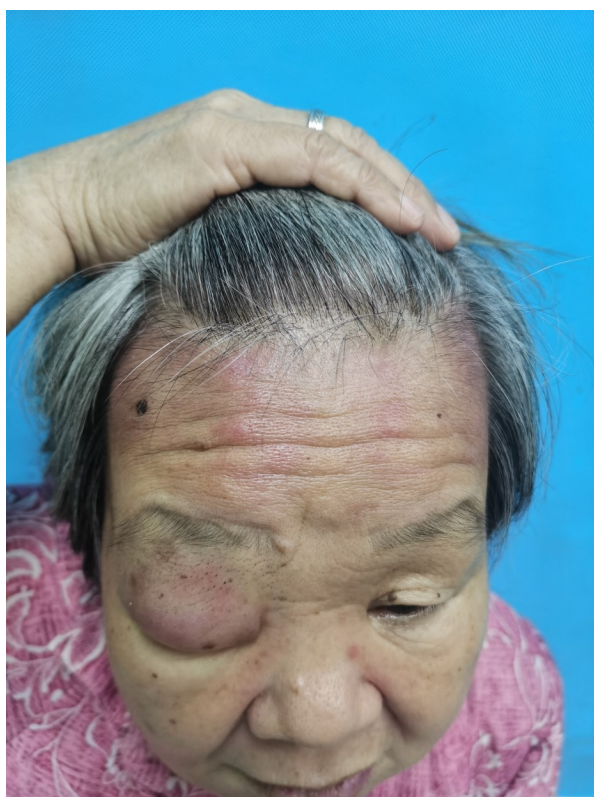

Before treatment

**Skin lesions on the upper
back (Shawl sign)**



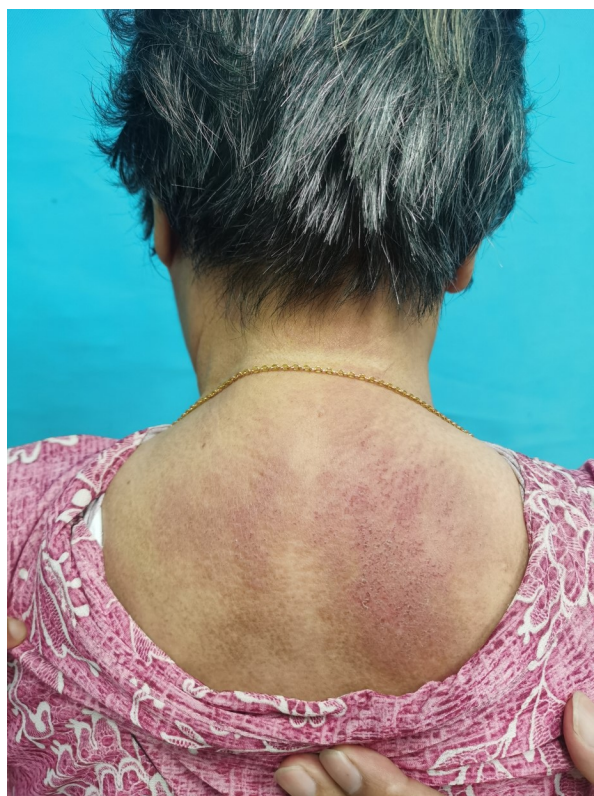

Before treatment

**Gotttron's
papules were
absent.**



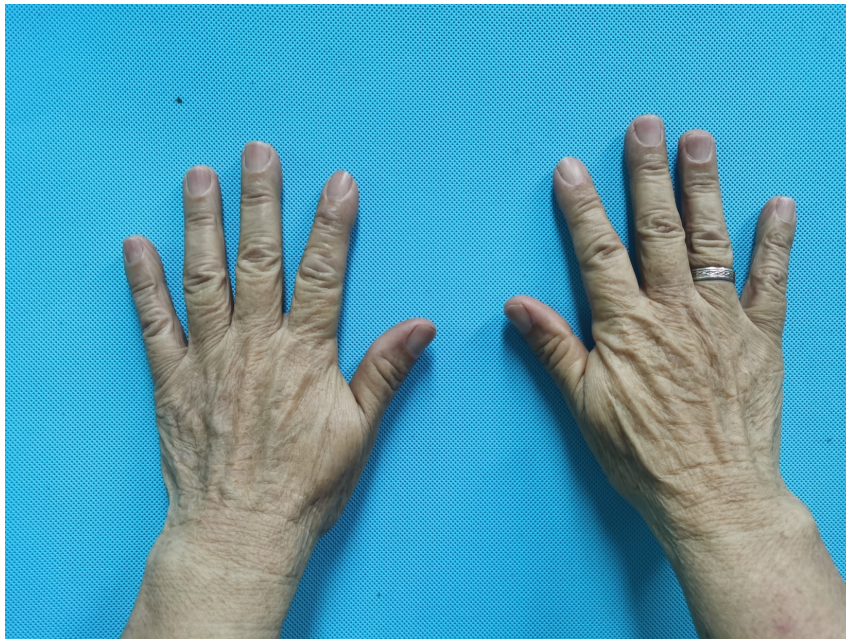

Two weeks after treatment



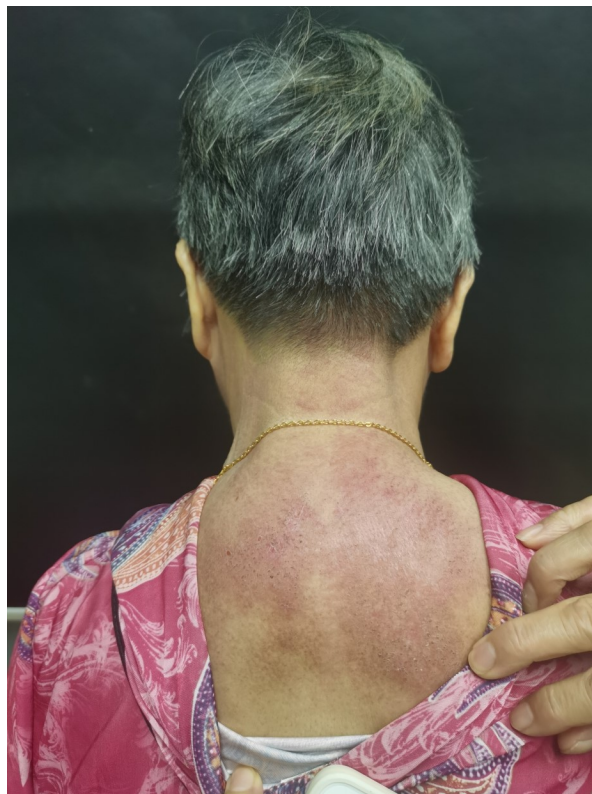

PAS staining

Basement membrane thickening

