Fig. S1. PRISMA flow diagram of search strategy and article selection.



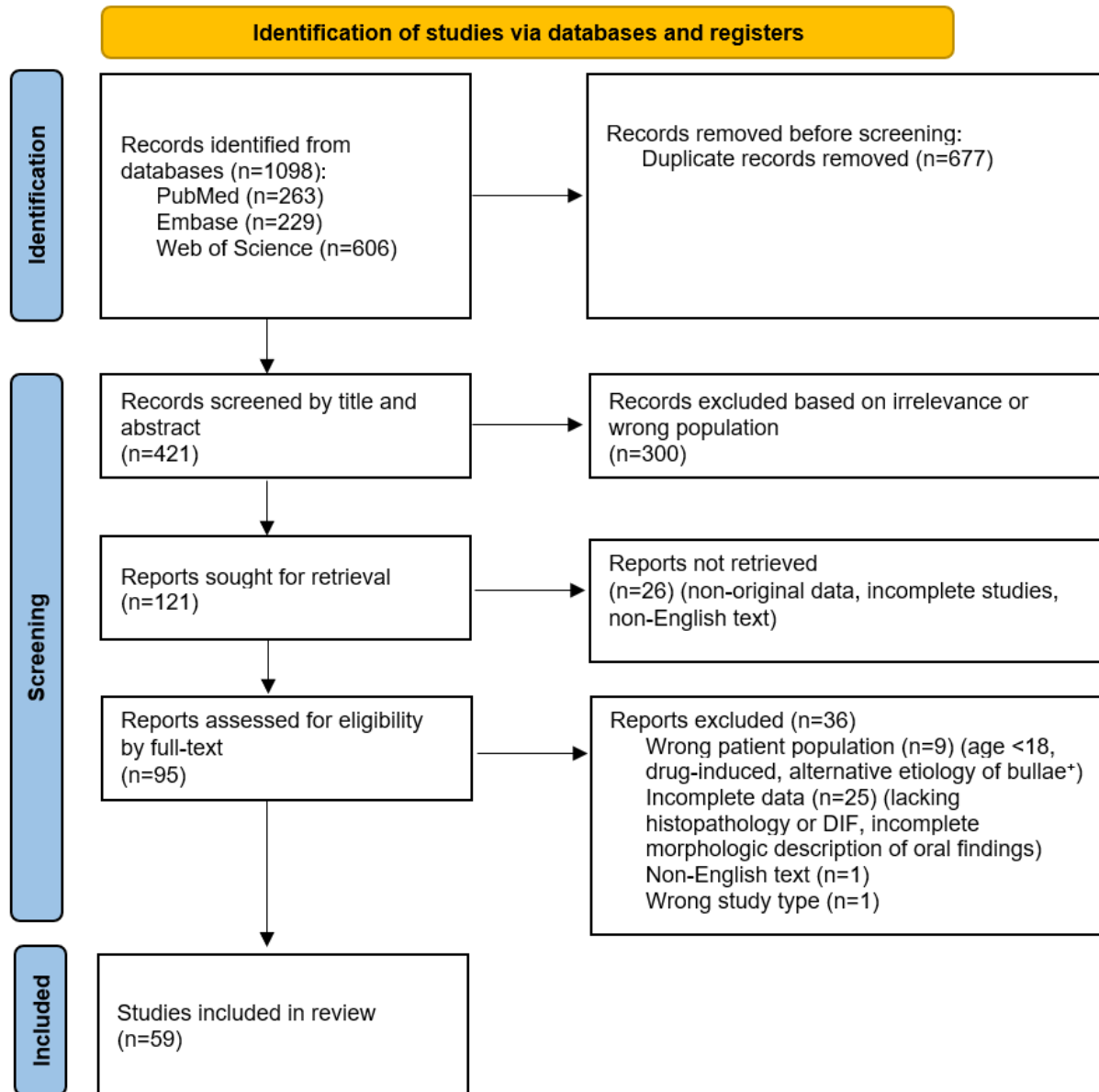

*Including TEN-like acute cutaneous lupus, erythema multiforme major/minor, Rowell's syndrome, bullous cutaneous vasculitis, and/or exuberant vacuolar degeneration within inflammatory cutaneous lupus lesions; as well as other co-existent bullous disorders (such as bullous pemphigoid, linear IgA disease, EBA) not consistent with BSLE.

DIF: Direct immunofluorescence.