

## REVIEW ARTICLE

# Metastatic Melanoma – A Review of Current and Future Treatment Options

Emanuel MAVERAKIS<sup>1,2</sup>, Lynn A. CORNELIUS<sup>3</sup>, Glen M. BOWEN<sup>4</sup>, Tiffany PHAN<sup>1</sup>, Falin B. PATEL<sup>1</sup>, Sarah FITZMAURICE<sup>1</sup>, Young HE<sup>1</sup>, Barbara BURRALL<sup>1</sup>, Christopher DUONG<sup>1</sup>, April M. KLOXIN<sup>5</sup>, Hawa SULTANI<sup>1</sup>, Reason WILKEN<sup>1</sup>, Steve R. MARTINEZ<sup>6</sup> and Forum PATEL<sup>1</sup>

Departments of <sup>1</sup>Dermatology and <sup>6</sup>Surgical Oncology, University of California, Davis, Sacramento, <sup>2</sup>Veterans Affairs Northern California Health Care System, Mather, <sup>3</sup>Division of Dermatology, Washington University School of Medicine, St. Louis, <sup>4</sup>Department of Dermatology, University of Utah, Salt Lake City, and <sup>5</sup>Department of Chemical & Biomolecular Engineering, University of Delaware, Newark, USA

**Despite advances in treatment and surveillance, melanoma continues to claim approximately 9,000 lives in the US annually (SEER 2013). The National Comprehensive Cancer Network currently recommends ipilimumab, vemurafenib, dabrafenib, and high-dose IL-2 as first line agents for Stage IV melanoma. Little data exists to guide management of cutaneous and subcutaneous metastases despite the fact that they are relatively common. Existing options include intralesional Bacillus Calmette–Guérin, isolated limb perfusion/infusion, interferon- $\alpha$ , topical imiquimod, cryotherapy, radiation therapy, interferon therapy, and intratumoral interleukin-2 injections. Newly emerging treatments include the anti-programmed cell death 1 receptor agents (nivolumab and pembrolizumab), anti-programmed death-ligand 1 agents, and oncolytic vaccines (talimogene laherparepevec). Available treatments for select sites include adoptive T-cell therapies and dendritic cell vaccines. In addition to reviewing the above agents and their mechanisms of action, this review will also focus on combination therapy as these strategies have shown promising results in clinical trials for metastatic melanoma treatment. *Key words:* Stage III; Stage IV; IL-2; CTLA-4; PD-1.**

Accepted Dec 10, 2014; Epub ahead of print Dec 18, 2014

Acta Derm Venereol 2015; 95: 516–524.

Emanuel Maverakis, MD, Department of Dermatology, University of California, Davis School of Medicine, 3301 C Street, Suite 1400, Sacramento, CA 95816, USA. E-mail: emaverakis@ucdavis.edu

There have been over 1,500 academic papers published on the use of traditional chemotherapy for metastatic melanoma with no evidence for survival benefit. Recent advances in strategies to either block signal transduction (BRAF inhibition) and/or enhance anti-tumor immune responses (CTLA-4 blockade) have led to the first clinical trials in history where treatment has been associated with a survival benefit. To date, these survival benefits have only been modest but they do pose a proof of concept: highly targeted therapeutic strategies for cancer can increase survival (1).

Patients with Stage IV melanoma continue to have a poor prognosis, with a mean survival of 8–10 months in large cohort analysis studies (2). For a more accurate prognosis, patients with stage IV disease can be further subdivided into those with only cutaneous metastases (IVa), lung metastases (IVb), or other visceral metastases (IVc) to yield associated 5-year survival rates of 18.8%, 6.7%, and 9.5%, respectively (2). Patients with cutaneous melanoma metastases (Stage IIIb or IVa) are frequently treated with local excision; however this treatment approach does not address the microscopic in-transit malignant cells present which often give rise to future tumors. BRAF inhibition or cytotoxic T-lymphocyte antigen 4 (CTLA-4) blockade have emerged as useful options for IVb and IVc patients, but it is unclear if these agents should be applied to patients with stage IIIb or IVa disease. Herein, we will review all treatment modalities and explore future directions for patients with advanced melanoma including patients with cutaneous only metastases.

## SURGERY

Cutaneous melanoma metastases come in 3 varieties: satellite within 2 cm from the primary tumor, in transit which are >2 cm from the primary tumor but within the same region as the primary, and distant metastases outside of the region of the primary tumor. Both satellite and in transit metastases occur via dermal lymphatic circulation and are designated as N2c in the TNM staging system (2). Patients with N2c disease without nodal metastasis have a 60% 5-year survival rate versus 36% for those with synchronous nodal metastases (3). Distant dermal metastases imply a hematogenous route of travel, allowing for cutaneous deposition of melanoma cells far from the primary site. Currently there is no gold standard therapy for dermal metastases but surgery is an attractive option because patients are quickly rendered “disease-free” with relatively limited associated morbidity. In contrast, systemically administered therapies require prolonged treatment courses to achieve relatively inferior local response rates. In addition to effective palliative

management of local disease, excision of systemic, particularly solitary lung melanoma metastases may also increase patient survival (4). Data in support of this is mainly from patients with advanced melanoma. Wong et al. (5) reported a 5-year survival rate of 20% in 144 patients who underwent surgical resection of non-regional melanoma metastases and a phase II trial by the Southwest Oncology Group reported overall 3- and 4-year survival rates of 36% and 31%, respectively, in stage IV melanoma patients (6). Other retrospective studies have demonstrated similar numbers. However, selection bias could have contributed to the excellent survival rates reported in these studies.

Because surgery alone cannot identify and address microscopic metastases, clinical trials are testing combination strategies such as surgical resection in conjunction with systemic targeted therapies. For example, prior to the advent of targeted immunotherapy, a Malignant Melanoma Active Immunotherapy Trial (MMAIT) reported 5-year overall survival rates of 42.3% and 63.4% (stage IV and III, respectively) using postoperative adjuvant immunotherapy with *Bacillus Calmette-Guerin* (BCG) and an allogeneic melanoma vaccine (MCV) (7). More recent approaches are outlined in later sections.

#### ISOLATED LIMB PERFUSION/ISOLATED LIMB INFUSION

Traditionally, locally recurrent metastatic melanoma of the limb has been treated with surgery, chemotherapy, and finally amputation as the cancer progresses. More recently, isolated limb perfusion (ILP) has emerged as an effective limb salvaging therapy for widespread regional cutaneous and subcutaneous metastases. In ILP, high local doses of chemotherapy are delivered to the patient under an extracorporeal circuit that isolates the affected limb, thereby avoiding systemic toxicity. The rationale of this delivery system is that high local doses of cytotoxic agents can be delivered with minimal systemic adverse events. Early trials have reported overall response rates of 30–60% with half achieving complete remission (8).

ILP is most commonly performed with the alkylating agent melphalan, ideally under hyperthermic conditions. Hyperthermia enhances the cytotoxicity of melphalan and increases its uptake into neoplastic cells (9–11). Addition of hyperthermia to melphalan perfusion has been found to increase overall response rates to 80–90% and complete response rates to 25–60%.

More recently, the addition of tumor necrosis factor (TNF) and interferon (IFN)- $\gamma$  to melphalan perfusion has been found to increase overall response to ILP. In a recent phase III trial, the combination of TNF, IFN- $\gamma$ , and melphalan achieved a complete response rate of 80% (12). Subsequent studies that included TNF in

combination with melphalan all yielded very good response rates, with the exception of one randomized control trial (13) which has received criticism for the timing of its endpoint analysis and uniformly low response rates in both groups. In a systematic review of 22 studies, 556 ILP's with TNF + melphalan yielded a median complete response of 68.9% compared to 46.5% with 562 ILP's with melphalan alone (14).

Although ILP achieves high initial response rates, a lack of comparative trials precludes any reasonable attempt at characterizing survival benefit. Many believe that ILP does not impart an overall survival or disease-free survival benefit (15). One center's experience with 103 patients who had received ILP reported a 5-year overall survival rate of 26% and disease-free survival of 12% (16).

A similar technique, isolated limb infusion (ILI), was developed in the 1990's as a less invasive alternative to ILP. ILI differs from ILP in that it is performed percutaneously rather than surgically (17). Although no trial has compared the two, ILI has produced similar response rates to ILP and appears to be a viable alternative in patients who are unfit for or who do not wish to undergo ILP.

#### CRYOTHERAPY

Cryotherapy with liquid nitrogen was previously used as a non-invasive targeted treatment for limited cutaneous metastatic melanoma (18). Theoretically, this therapy results in tumor antigen release through local trauma to the area and thus has the potential to elicit a systemic anti-melanoma immune response. However, the tumor-specific immune response following cryotherapy seems to be inferior when compared to other destructive modalities (19).

#### RADIATION THERAPY

Radiation therapy (RT) is used in 1–6% of patients with melanoma in the US. It is commonly used as adjunct therapy or as palliative therapy, particularly for patients with brain metastases, delivered as stereotactic gamma knife radiosurgery (20). In the setting of inoperable disease, RT is a reasonable option for palliation. In one study employing high dose therapy, reported response rates ranged from 67–100%, although in practice this is seldom observed (21).

One potential benefit of RT over surgical management is that RT can possibly induce an abscopal (away from the target) effect in which both the treated tumor, as well as non-irradiated sites, show a response to the treatment. Although the mechanism for the abscopal effect is not well characterized, it is thought to be immune-mediated. RT can promote cross-priming, the process by which

released tumor antigens are presented in the context of MHC class I molecules by dendritic cells. Locally activated CD8<sup>+</sup> T cells can then migrate to tumors at distant sites and induce tumor lysis (22). Recent phase I trials of stereotactic body radiotherapy in combination with IL-2 in 7 patients with metastatic melanoma resulted in a 71.4% response rate (23). Currently, patients are being recruited for a clinical trial to compare IL-2 alone versus IL-2 with RT (NCT01416831).

## BRAF INHIBITION

The *BRAF* gene encodes for a serine/threonine kinase that participates in the MAP kinase pathway (24). Mutations in the *BRAF* gene are present in 40–70% of melanomas, leading to constitutive activation and uncontrolled cellular proliferation. Vemurafenib (Table I) and dabrafenib are BRAF inhibitors specific to melanomas harboring the BRAF V600E and V600E/K mutations, respectively (25–27). A phase III trial compared vemurafenib to dacarbazine in patients with previously untreated, unresectable stage III/IV melanoma (28). The vemurafenib arm demonstrated superior overall survival (86% versus 64% at 6 months) and progression-free survival (median 5.3 months versus 1.6 months when compared to dacarbazine alone). The overall response rate was 48% for vemurafenib and 5% for dacarbazine. Given vemurafenib's superior response, the trial was stopped early at interim analysis and crossover from dacarbazine to vemurafenib was suggested (28). A subsequent single-arm phase II trial with a median follow-up of 12.9 months demonstrated a median overall survival of 15.9 months for vemurafenib-treated melanoma patients; 32.9% of the vemurafenib responders (complete and partial) maintained their response through the end of the trial (1). A combination of surgical excision with adjuvant vemurafenib is currently being studied in an ongoing trial (NCT01667419), and neoadjuvant therapy to decrease tumor volume prior to surgical intervention in otherwise inoperable tumors is also an area of active investigation.

Table I. Therapies used to treat melanoma

Treatments	Evidence <sup>a</sup>	Reference
BRAF inhibitor		
Vemurafenib	1	1, 25, 28
Intralesional IL-2	4, 5	37–44
Adoptive cell therapy	6	100–103
Anti-CTLA4 therapy		
Tremolimab (CP-675,206)	1	104, 105, 111
Ipilimumab (MDX-010)	1	107, 110, 112, 114
Ipilimumab and Dacarbazine	1	113
Anti-PD-1		
Pembrolizumab	1	117, 118
Nivolumab	4	116

<sup>a</sup>Evidence: 1: Randomized controlled trial; 2: Case series; 3: Case report; 4: Phase I study; 5: Phase II study; 6: Cohort study.

Although the increase in survival with vemurafenib alone has been modest, combination therapies using this agent along with other targeted therapies and immunotherapies, are currently under investigation. One approach using targeted therapies will require understanding the mechanisms involved in the development of vemurafenib resistance and subsequently design multidrug regimens that block these survival pathways. In fact, identifying these resistance pathways in a given patient may allow for a more “personalized medicine” approach (29). A phase II clinical trial of BRAF V600E-positive patients treated with oral vemurafenib found that the reactivation of MAPK, as observed by elevated ERK1/2 phosphorylation levels, was due to the appearance of secondary mutations in NRAS and MEK, such as NRASQ61, MEK1Q56P, and MEK1E203K (30, 31); however a preexisting MEK1 mutation prior to the use of vemurafenib did not predispose to resistance (32). Additional mechanisms of resistance to BRAF inhibitors include the activation of MAPK-redundant signaling through the overexpression of receptor tyrosine kinases, resulting in AKT activation and RAS-CRAF-MEK signaling (33). To counteract these resistance mechanisms, a phase III trial is studying the efficacy of vemurafenib plus a MEK inhibitor versus vemurafenib alone (NCT01689519). Ongoing studies are also looking at using high dose IL-2 (NCT01683188); decitabine (NCT01876641); and bevacizumab (NCT01495988), a monoclonal antibody inhibitor of VEGF-A with vemurafenib in BRAF V600E positive patients.

Patients treated with vemurafenib have an increased incidence of squamous cell carcinoma and keratoacanthoma, especially in older patients with chronic sun damage. The increased incidence of squamous cell carcinoma in these patients has been shown to occur as a result of comorbid mutations in the *RAS* gene in patients that have a mutation in *BRAF*. Thus, concomitant treatment with a MEK inhibitor is also a means to counteract this side effect and reduce the frequency of squamous cell carcinomas in vemurafenib-treated patients (34).

## IMMUNOTHERAPY

### Systemic IL-2

In 1998, the FDA approved high-dose intravenous IL-2 as therapy for metastatic melanoma. IL-2 is a glycoprotein secreted by T helper cells. It promotes T-cell proliferation and the development of lymphokine-activated killer (LAK) cells, which have the ability to directly lyse tumor cells (Fig. 1) (35). Intravenous delivery of IL-2 produces an overall response rate of 16% and a complete response rate of 6% in patients with metastatic melanoma (36). However, due to IL-2-induced vascular

leak syndrome (VLS) and other associated toxicities, intravenous IL-2 therapy is limited to relatively healthy individuals. IL-2 is also currently being investigated in combination with anti-CTLA-4 therapy with lymphodepletion and adoptive cell transfer (NCT01701674).

### Intralesional IL-2

To reduce systemic toxicity and increase local therapeutic effects, many groups have adopted an intralesional approach for IL-2 (see Table I) administration for treatment of cutaneous melanoma metastases. Three different clinical trials of intralesional IL-2 resulted in complete response rates of 62.5%, 40.7%, and 69% (37–39). Similarly, a case series of 39 patients treated with intralesional IL-2 reported a complete response rate of 76% (40), and another demonstrated a 100% response rate when 64 cutaneous and subcutaneous metastatic lesions in 3 patients were treated with biweekly administration of high-dose intralesional IL-2 in combination with imiquimod (41). Although these results are exciting, one concern is the possibility that intralesional IL-2 will expand regulatory T cells (Tregs). Tregs, an inhibitory T-cell population, are known to express the high affinity IL-2 receptor, CD25, which allows them to readily expand in response to IL-2 (42, 43). Thus, intralesional IL-2 may promote a systemic suppressive response by expanding Tregs. However, there are a few studies to suggest that patients treated with intralesional IL-2 have an increase in inflammatory T cells rather than Tregs and it has been suggested that these patients may live longer. Specifically, one study demonstrated an increased number of IFN- $\gamma$

secreting T cells after administration of intralesional IL-2 (44) and a phase II clinical trial reported that there were no additional deaths from melanoma in patients who had survived for at least 25 months after initiation of intralesional IL-2 therapy, regardless of stage (38). These results are promising given that the reported 5-year survival for patients with cutaneous melanoma metastases is approximately 18% (2, 45). Additional studies will be needed to verify these results, especially since prior studies with intravenous IL-2 failed to demonstrate improvement in overall survival (46). We consider intralesional IL-2 regimens, especially in combination with topical imiquimod, to be a reasonable first line treatment for patients with cutaneous melanoma metastases. Ideally, future studies will compare these treatments head-to-head against surgical excision and/or systemic medications.

### Imiquimod/toll-like receptor activation

Through activation of immune cells via the toll-like receptor 7 (TLR7)-MyD88-dependent signaling pathway, topical application of imiquimod induces the production of a variety of cytokines including IFN- $\alpha$ , TNF, and IL-12 (47, 48). This in turn contributes to the strong anti-tumor and anti-viral properties of this small molecule (49–51). Several neoplasms have been successfully treated with imiquimod: basal cell carcinoma, squamous cell carcinoma, extramammary Paget's disease, lymphoma, and melanoma (37, 49, 50, 52–58). However, some tumors are resistant to imiquimod therapy. It is well documented that subcutaneous and dermal melanomas are resistant to imiquimod (37, 59). The resistance mechanisms are multifactorial. Metastatic melanomas may develop resistance to the death receptor-independent apoptotic pathways induced by imiquimod (60). Secondly, poor drug penetration may limit the activation of plasmacytoid dendritic cells, which are normally recruited and activated in response to topical imiquimod (61–63). Finally, some melanocytic neoplasms such as dysplastic nevi seem to be uniformly resistant to imiquimod therapy (61, 64). Given these resistance mechanisms, we do not recommend imiquimod as a monotherapy option for treatment of cutaneous metastases.

### Bacillus Calmette-Guérin

BCG is an attenuated live bovine tuberculosis bacillus that is used as a vaccination for human tuberculosis. BCG has also been employed to treat a variety of different malignancies. Initial attempts using BCG to treat melanoma showed some promise, but ultimately, enthusiasm for this modality decreased due to poor efficacy and the risk of death due to anaphylactic shock and development of infectious granulomas at sites of injection (65, 66). However, interest in BCG is again



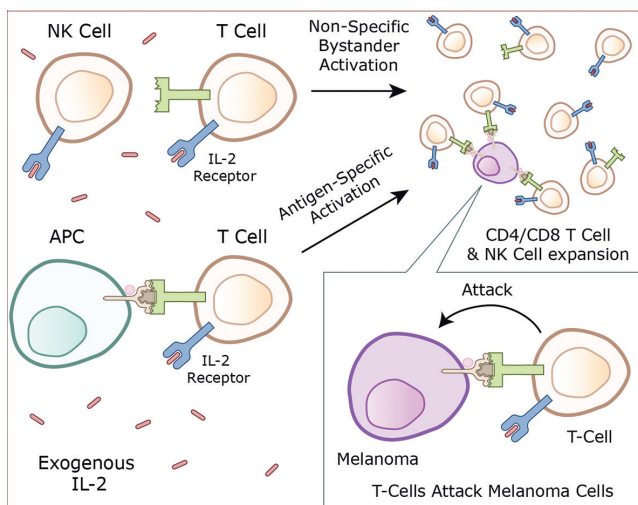

**Fig. 1.** Exogenous interleukin (IL)-2 promotes anti-melanoma immune responses. IL-2 is a cytokine usually produced by activated CD4<sup>+</sup> T cells. When used as a melanoma therapeutic, it is delivered either systemically or intralesionally. IL-2 promotes the proliferation, differentiation, and survival of CD4<sup>+</sup> and CD8<sup>+</sup> T cells as well as natural killer (NK) cells. The IL-2-induced expansion of these cells can occur in an antigen-specific or antigen-nonspecific fashion.

on the rise given a number of reports identifying an inverse correlation between the incidence of cancer and the frequency of early life vaccinations with BCG or vaccinia in one retrospective analysis (67). In these studies, vaccinated patients experienced a 50% reduction in melanoma mortality risk over a study period of 5 years (67, 68). An inverse correlation was also noted for a history of BCG or vaccinia vaccination and Breslow's thickness, which is an important prognostic marker (67). The mechanism for this therapeutic benefit is unknown but it is interesting to note that both BCG and vaccinia, have sequence homologies with the HERV-K-MEL antigen, a product of a pseudo-gene closely related to endogenous retroviral genes (68).

Current clinical studies are evaluating the efficacy of different BCG-based treatment strategies for metastatic melanoma. For example, intralesional administration of BCG followed by intravenous infusion of ipilimumab in patients with stage III and stage IV melanoma is currently under investigation (NCT01838200). Other studies are evaluating treatment with CSF470 (a vaccine consisting of 4 lethally irradiated melanoma cell lines) plus BCG and molgramostin (rHuGM-CSF) for stage II and III melanoma (NCT01729663).

#### *Interferon therapy*

IFN- $\alpha$  is a type 1 interferon endogenously produced by macrophages, T cells, and natural killer cells that has been shown to have anti-tumor properties (69, 70). In humans, the benefit of IFN- $\alpha$  in the treatment of metastatic melanoma is controversial as the data on survival outcomes have been largely inconsistent between different trials. Initial meta-analyses of randomized control trials reported that IFN- $\alpha$  therapy is associated with a statistically significant improvement in disease-free survival but not in overall survival (71, 72). However, in a later randomized controlled trial, 444 patients who had undergone complete lymph node dissection were randomized to receive either adjuvant subcutaneous IFN- $\alpha$  2a (3 MU) 3 times weekly or observation alone; the IFN therapy resulted in significantly improved disease-free survival (39% versus 27% at 4 year follow-up) and overall survival (59% versus 42% at 4 year follow-up) compared to observation (73). In another large randomized controlled trial, 1,256 patients with resected stage III melanoma were randomized to pegylated IFN- $\alpha$  2b or observation for a median treatment duration of 12 months (74). This group reported a recurrence-free survival advantage in the IFN group (45.5% versus 38.9% over 4 years) but no difference in overall survival between the groups (74). Finally, in a meta-analysis of 14 randomized controlled trials, Mocellin et al. (75) reported significantly improved disease-free survival (18% risk reduction) and overall survival (11% risk reduction) in patients receiving IFN therapy. Despite the inconsistencies in overall survival

outcomes, it does appear that adjuvant IFN- $\alpha$  therapy has a disease-free survival benefit in certain patients. More recent studies have indicated that both ulceration and tumor stage are predictive of IFN efficacy (76). However, treatment with IFN- $\alpha$  is also associated with significant toxicities. Many patients in the treatment groups experience severe fatigue, depression, and hepatotoxicity. In one study, pegylated IFN had to be discontinued due to toxicity in 31% of the patients (74).

With regards to treating cutaneous disease, there are several published case reports of intralesional IFN- $\alpha$  successfully treating melanoma *in situ*, either primary or recurrent (77–79). There are also published case reports of cutaneous metastases of melanoma as well as anorectal and esophageal melanoma responding to intralesional injections of IFN- $\beta$  (80–84).

#### *Cancer vaccines*

Cancer vaccines attempt to activate the immune system to recognize and destroy cancer cells. Both autologous and allogenic vaccination strategies have been employed but response rates have been usually low ranging from 10 to 20%. These vaccines can be univalent or polyvalent in design. Univalent vaccines stimulate the immune system to respond against one specific antigen or carbohydrate moiety. Polyvalent vaccines allow the host to mount an immune response against multiple tumor antigens. Polyvalent strategies may incorporate allogenic whole cells, autologous tumor cells, shed tumor antigens, recombinant proteins, or tumor lysates (85).

Peptides derived from the melanoma antigens MART-1, Melan-A, gp100, and tyrosinase have all been employed in cancer vaccines. Vaccination with the gp100:209–217(210M) peptide resulted in high levels of circulating T cells which could recognize and kill melanoma cancer cells *in vitro* (86). In a single-group, phase II study, patients with metastatic melanoma were immunized with a gp100:209–217(210M) peptide vaccine in Montanide ISA-51 (incomplete Freund's adjuvant), followed by high-dose IL-2. This resulted in an objective clinical response in 42% of patients (87).

Schwartzentruber et al. (86) conducted a randomized, phase III trial involving 185 patients with stage IV or locally advanced stage III cutaneous melanoma. Patients were randomly assigned to receive IL-2 alone or gp100:209–217(210M) plus Montanide ISA-51 once per cycle, followed by IL-2. The vaccine–IL-2 group, as compared with the IL-2-only group, had a significant improvement in overall clinical response (16% versus 6%,  $p=0.03$ ), as well as longer progression-free survival (2.2 months versus 1.6 month  $p=0.008$ ). The median overall survival in the vaccine–IL-2 group was longer than in the IL-2-only group (17.8 months versus 11.1 months  $p=0.06$ ). Thus, combining melanoma vaccines with IL-2 seems to add a modest benefit over IL-2 alone.

Carreno and colleagues from Washington University in St. Louis (88) investigated the role of IL-12p70 in melanoma patients by developing a vaccine with CD40L/IFN- $\gamma$ –matured, IL-12p70–producing dendritic cells. Of the 7 patients treated with the vaccine, 6 developed sustained immunity against 3 separate gp100 melanoma antigens but only 3 of the 6 had a clinical response (1 complete remission and 2 partial responses). The production of IL-12p70 positively correlated with the development of antigen-specific CD8 T cells. Non-responders were seen to have lower IL-12p70 concentrations. Of note, non-responders were found to have a defect in IL-12p35 transcription, which led to decreased IL-12p70 production.

### *Oncolytic vaccines*

Intralesional therapy for solid tumors has certain theoretical advantages over intravenous immunotherapy. For example, designing a melanoma-specific vaccine or engineering a T-cell adoptive transfer strategy will be difficult without specific knowledge of the tumor-derived determinants expressed by a particular melanoma. Unfortunately, MHC haplotypes alone cannot predict what antigens will be presented by a tumor because HLA-matched individuals may still respond to different antigenic determinants due to subtle differences in their antigen processing machinery (89). With intralesional immunotherapy, advanced knowledge of the melanoma antigens or the T-cell determinant structure is not required. Theoretically, the intralesionally-administered immunotherapy will induce a systemic immune response directed against the naturally processed and presented tumor antigens. For this reason, intralesional therapy holds great promise for the treatment of metastatic melanoma, especially cutaneous metastases.

In theory any systemic cancer vaccine can also be administered intralesionally. However, one oncolytic vaccine was specifically designed for the intralesional route. Talimogene laherparepvec (Oncovex or T-Vec) is a herpes simplex virus genetically engineered to express GM-CSF. Since it lacks ICP 34.5 and ICP 47, the virus prefers to grow in malignant cells. Thus, when administered intralesionally, it will specifically lyse tumor cells and create a high local concentration of GM-CSF (90–92). The GM-CSF then attracts dendritic cells, which in turn process the remnants of dying melanoma cells and present these tumor antigens to T cells. In a phase II trial, Oncovex vaccination produced an objective clinical response rate of 26% in patients with stage IIIc or IV melanoma (93). Complete responses were not observed. Phase III trials are currently in progress (94).

One aspect of oncolytic viral therapy that is very encouraging is that responses have been documented at sites distant from the injection sites, a phenomenon known as an abscopal effect. As mentioned earlier, abscopal responses are sometimes seen in radiotherapy

for cancer where a specific tumor site is treated and distant responses to untreated sites are observed. The fact that abscopal responses are being observed with oncolytic viral therapy confirms a dual action, namely a direct tumor lysing action at the site of injection and a systemic anti-cancer immune response capable of acting at non-injected sites.

### *Adoptive cell therapy*

Early studies in murine models demonstrated the presence of lymphocytes in transplantable murine tumors (95–98). Subsequent studies showed that these “tumor infiltrating lymphocytes” (TIL) had potent anti-tumor activity when expanded *ex vivo* and reintroduced into tumor bearing hosts, a strategy used to treat lung and liver metastases (95–99).

In humans, adoptive cell therapies (Table I) utilizing TILs in combination with IL-2 have been promising. In one study, 86 patients with metastatic melanoma received autologous TILs plus high-dose intravenous IL-2. This resulted in an overall objective response rate of 31% with a complete response rate of only 5.8% (100). Lymphodepletion prior to TIL infusion has been employed in an effort to improve the *in vivo* microenvironment by reducing competition for growth factors and cytokines. Elimination of the native lymphocytes also opens up considerable “space” for the adoptively transferred cells, which can undergo homeostatic expansion to fill the vacated real estate. In one study, lymphodepletion with cyclophosphamide and fludarabine prior to infusing TILs resulted in an overall response rate of 51% (101). However, the complete response rate did not exceed 10% (101). In a follow-up study, metastatic melanoma patients received total body irradiation (2 or 12 Gy) in addition to lymphodepletion with chemotherapy prior to TIL infusion. This resulted in an objective response rate of 52% and 72% and a complete response rate of 22%, the majority of which remained disease free at 3-year follow-up (102). Thus, lymphodepletion has a positive effect on adoptive cell transfer therapy.

Although TILs have not been studied extensively in patients with cutaneous metastatic melanoma, adoptive transfer of TILs may be a reasonable option for refractory cutaneous lesions. It is an exciting possibility because cutaneous metastases are easily accessible to surgical sampling and TIL harvesting. However, several limitations still exist with this technique. For one, it is very difficult to generate sufficient quantities of tumor-specific lymphocytes that can maintain their tumor-killing activity *in vivo*. Studies have suggested that less than 50% of melanomas will have TILs of sufficient potency (102). In addition, not all TILs are tumor reactive and selective expansion of tumor-specific clones without the concomitant expansion of bystander T cells remains challenging, labor intensive, expensive, and technically difficult.

Other methods are being studied in an attempt to overcome the barriers associated with TIL therapy. For example, T cells can be genetically engineered to express melanoma-specific TCRs. In one example, a retrovirus was used to transduce peripheral blood lymphocytes (PBL) to express a MART-1-specific TCR (Fig. S1<sup>1</sup>). Adoptive transfer of these cells induced a complete response in 2 out of 13 patients with MART-1-expressing melanomas (103).

In summary, current evidence suggests that immunotherapy with adoptive transfer of TILs is a promising avenue to treat patients with refractory metastatic melanomas. However, it is a technically challenging process and until melanoma-reactive lymphocytes can be efficiently manufactured, transferred, and maintained *in vivo* with their anti-tumor properties intact, it will be difficult to implement these therapies into routine clinical practice.

### Anti-CTLA4 therapy

CTLA-4 is a transmembrane inhibitory receptor expressed on activated T lymphocytes (104–106). Upon binding to B7.1 or B7.2, CTLA-4 down-regulates T cell activation by inducing cell cycle arrest, inhibiting IL-2 secretion, and by down regulating T-cell cytokine receptors (105, 107–110). Due to its T-cell inhibitory effects, CTLA-4 blockade with anti-CTLA-4 monoclonal antibodies (see Table I) allows for unopposed T-cell activation, breaking of tolerance to tumor antigens, and ultimately tumor lysis (Fig. 2) (109).

Tremelimumab, a human monoclonal IgG2 anti-CTLA-4 antibody, was the first anti-CTLA-4 agent to be investigated in patients with metastatic melanoma (104). In phase I/II clinical trials, tremelimumab demonstrated antitumor activity in select stage III/IV melanoma patients (105). Although initial data was promising, a phase III study was later halted after tremelimumab failed to show any benefit over chemotherapy (111).

Despite tremelimumab's demise, ipilimumab, a human monoclonal IgG1 anti-CTLA-4 antibody, has been shown to benefit patients with metastatic melanoma in multiple clinical trials. In a randomized, double-blind, phase III study, 676 previously treated patients with unresectable stage III and IV melanoma received either ipilimumab monotherapy, ipilimumab in combination with gp100 peptide vaccine, or gp100 peptide vaccine monotherapy. They were then followed for up to 55 months (112). Median survival was significantly higher in the ipilimumab monotherapy arm (10.1 months) and in patients receiving ipilimumab in combination with gp100 (10.0 months) compared to gp100 monotherapy (6.1 months). There was no significant difference between ipilimumab monotherapy and ipilimumab in combination with gp100.

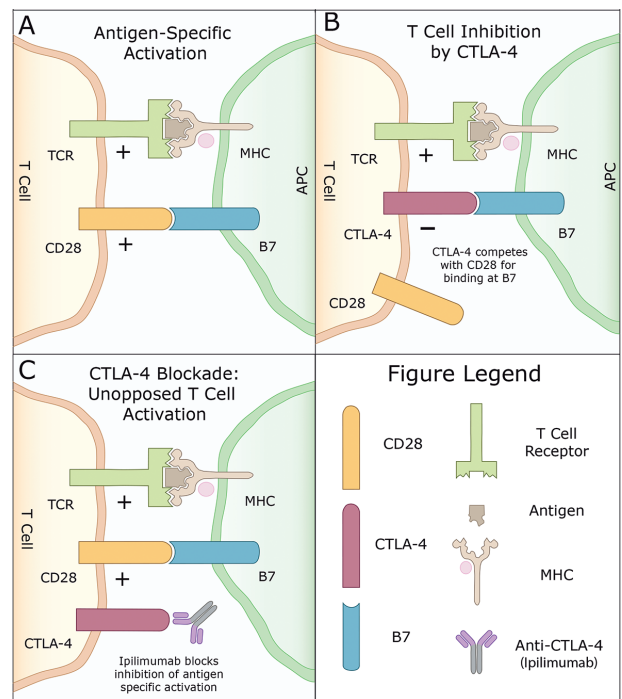

Fig. 2. Cytotoxic T-lymphocyte antigen (CTLA)-4 blockade supports unopposed T cell activation. A) For optimal T-cell activation the naïve T cell needs to receive two signals. T-cell receptor (TCR) recognition of its cognate presented in the context of an MHC molecule delivers the first signal. Not depicted here are the associated molecules CD3 and CD4 (or CD8, depending on the type of T cell), which are important for signal transduction and antigen recognition, respectively. Signal two is then provided by the CD28-B7 interaction. Once the T cell has received both signals, it then becomes activated. B) Following T-cell activation, CTLA-4-outcompetes CD28 for B7 binding. This competition allows T-cell activation to be attenuated as CTLA-4 transduces a negative signal to the T cells. C) Treatment with ipilimumab (anti-CTLA-4) blocks the negative signal that is usually delivered by CTLA-4. This allows CD28 to continuously interact with B7 and send a positive signal to the T cells, resulting in increased T-cell proliferation and promoting the generation of effector T cells.

In a separate phase III study, 502 patients with untreated stage III/IV melanoma were randomized to receive either ipilimumab in combination with dacarbazine or dacarbazine monotherapy with overall survival as the primary outcome measure (113). In this study, the ipilimumab and dacarbazine group demonstrated an increased overall survival (11.2 months) when compared to dacarbazine monotherapy (9.1 months). Overall survival rates at 12 months were 47.3% and 36.3% respectively (113). In a phase II trial, 75 patients with stage IIIc/IV melanoma status post resection were treated with ipilimumab. Significant immune-related adverse events (colitis, hypophysitis), defined as grade II, III, or IV, were seen in 37% of the patients, but they correlated with a longer relapse-free survival (114).

In a small percentage of patients, ipilimumab has induced a complete response; in some patients, up to 99 months has been reported (115), although the overall survival benefit in most patients has been modest. The

<sup>1</sup><https://doi.org/10.2340/00015555-2035>

ipilimumab clinical trials have, however demonstrated that utilizing pharmacologic agents to modulate the immune system can be an effective strategy to control melanoma progression. In BRAFV600E negative patients, it may be reasonable to treat non-resectable cutaneous melanoma metastases with ipilimumab. A phase I clinical trial is currently underway studying the use of intralesional ipilimumab combined with IL-2 for cutaneous metastases of melanoma (NCT01672450).

### Anti-PD-1

The programmed cell death 1 receptor (PD-1), expressed by T cells, has two primary ligands; PD-L1, found on cancer cells and tumor-infiltrative macrophages; and PD-L2, found on antigen-presenting cells. When bound to PD-L1, PD-1 acts as a negative regulator of T cells. As with anti-CTLA-4 therapy, antibodies against both PD-L1 and PD-1 (Table I) have been developed to inhibit this down-regulatory pathway, allowing for unopposed T-cell activation (Fig. S2<sup>1</sup>). Ideally this will lead to activation of tumor-specific T cells and “bystander” T cells that may also contribute to the anti-cancer response. Recent phase I trials of nivolumab (anti-PD-1) in combination with ipilimumab (anti-CTLA4) and BMS936559 (anti-PD-L1) showed promise in treating patients with advanced melanoma (Fig. 3) (116). A phase 3 trial is currently ongoing comparing nivolumab, ipilimumab and a combination of nivolumab/ipilimumab (NCT01844505).

A second anti-PD-1 agent, pembrolizumab (formerly known as lambrolizumab) just recently was awarded FDA approval following data from an international multicenter, open-label, randomized, dose-comparative phase 1 study randomizing 173 patients with unresectable or metastatic melanoma, refractory to ipilimumab to receive pembrolizumab 2 mg/kg or 10 mg/kg intravenously once every 3 weeks. Overall response rate was achieved in 26% in both treatment arms. Adverse drug reactions included fatigue, rash and pruritus and no drug-related deaths were reported (117).

In an earlier published study, pembrolizumab was tested in 135 advanced melanoma patients, producing a response rate of 38%, with higher response rates seen in patients receiving a larger dose (10 mg/kg of body weight every 2 or 3 weeks compared to 2 mg/kg every 3 weeks). The median progression-free survival rate was greater than 7 months. Safety profile was similar to that of the most recent study (118). Combination therapies utilizing multiple immune modulating agents are showing great promise and will likely be common place in future treatment algorithms.

### CONCLUDING REMARKS

The past decade has given rise to a variety of targeted therapies that hold great promise for the treatment of

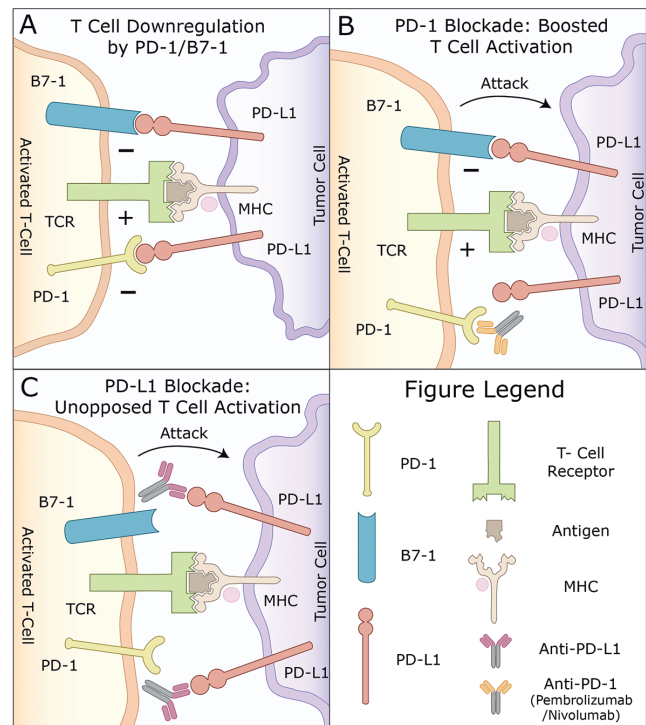

Fig. 3. Programmed cell death 1 receptor (PD-1) and programmed death-ligand 1 agents (PD-L1) promote T-cell killing of malignant melanoma. A) Similar to the way PD-L1-expressing antigen presenting cells can down-regulate T cells, malignant melanoma cells have a variety of mechanisms to prevent tumor-infiltrating T cells from mounting a cytotoxic anti-tumor immune response. One of these mechanisms is to express PD-L1, which has the ability to down regulate T cells by binding to PD-1 and B7-1 on their cell surface. B) PD-1 blockade with Pembrolizumab or Nivolumab boosts T-cell activation by preventing PD-1-mediated T-cell inhibition. C) PD-L1 blockage has the theoretical advantage in that it can block both the B7-1 and PD-1-mediated inhibition of activated T cells.

melanoma. Kinase inhibitors, immune activators, and a variety of combinations thereof are slowly increasing survival of these patients. Cutaneous metastases of melanoma provide a unique opportunity to evaluate the efficacy of traditionally systemic therapies as novel intralesional treatments. Thus, this patient population is ideal to more rapidly test creative strategies, which may lead to improved survival.

### ACKNOWLEDGMENT

*Funding sources:* EM is an early career awardee of the Howard Hughes Medical Institute and the Burroughs Wellcome Fund.

*The authors declare no conflict of interest.*

### REFERENCES

1. Sosman J, Kim K, Schuchter L, Gonzalez R, Pavlick A, Weber J, et al. Survival in BRAF V600-mutant advanced melanoma treated with vemurafenib. *N Engl J Med* 2012; 366: 707–714.
2. Balch CM, Gershenwald JE, Soong SJ, Thompson JF, Atkins MB, Byrd DR, et al. Final version of 2009 AJCC



- melanoma staging and classification. *J Clin Oncol* 2009; 27: 6199–6206.
3. Weide B, Faller C, Buttner P, Pflugfelder A, Leiter U, Eigentler TK, et al. Prognostic factors of melanoma patients with satellite or in-transit metastasis at the time of stage III diagnosis. *PLoS One* 2013; 8: e63137.
  4. Younes R, Abrao FC, Gross J. Pulmonary metastasectomy for malignant melanoma: prognostic factors for long-term survival. *Melanoma Res* 2013; 23: 307–311.
  5. Wong J, Skinner K, Kim K, Foshag L, Morton D. The role of surgery in the treatment of nonregionally recurrent melanoma. *Surgery* 1993; 113: 389–394.
  6. Sosman JA, Moon J, Tuthill RJ, Warneke JA, Vetto JT, Redman BG, et al. A phase 2 trial of complete resection for stage IV melanoma: results of Southwest Oncology Group Clinical Trial S9430. *Cancer* 2011; 117: 4740–4706.
  7. Morton DL, Mozzillo N, Thompson JF, Kelley MC, Faries M, Wagner S, et al. An international, randomized, double-blind, phase 3 study of bacillus Calmette-Guerin (BCG) plus allogeneic melanoma vaccine (MCV) or placebo after complete resection of melanoma metastatic to regional or distant sites. *J Clin Oncol* 2007; 25: Abstract 8508.
  8. Cumberlin R, DeMoss E, Lassus M, Friedman M. Isolation perfusion for malignant melanoma of the extremity: A review. *J Clin Oncol* 1985; 3: 1022–1031.
  9. Bhuyan B. Kinetics of cell kill by hyperthermia. *Cancer Res* 1979; 39: 2277–2284.
  10. Hahn G, Shiu E. Effects of pH and elevated temperature on the cytotoxicity of some chemotherapeutic agents on chinese hamster cells in vitro. *Cancer Res* 1983; 43: 5789–5791.
  11. Oleson J, Calderwood S, Coughlin C, Dewhirst M, Gerweck L, Gibbs Jr F, et al. Biological and clinical aspects of hyperthermia in cancer therapy. *Am J Clin Oncol* 1988; 11: 368–380.
  12. Fraker D, Alexander H, Ross R. A phase III trial of isolated limb perfusion for extremity melanoma comparing melphalan alone versus melphalan plus TNFalpha plus IFNgamma. *Ann Surg Oncol* 2002; 9: S8.
  13. Cornett WR, McCall LM, Petersen RP, Ross MI, Briele HA, Noyes RD, et al. Randomized multicenter trial of hyperthermic isolated limb perfusion with melphalan alone compared with melphalan plus tumor necrosis factor: American College of Surgeons Oncology Group Trial Z0020. *J Clin Oncol* 2006; 24: 4196–4201.
  14. Moreno-Ramirez D, Cruz-Merino L, Ferrandiza L, Villegas-Portero R, Adoracion N. Isolated limb perfusion for malignant melanoma: systemic review on effectiveness and safety. *Oncologist* 2010; 15: 416–427.
  15. Lens MB, Dawes M. Isolated limb perfusion with melphalan in the treatment of malignant melanoma of the extremities: a systemic review of randomised controlled trials. *Lancet Oncol* 2003; 4: 359–364.
  16. Lingam M, Byrnes D, Aitchison T, MacKie R, McKay A. A single centre's 10 year experience with isolated limb perfusion in the treatment of recurrent malignant melanoma of the limb. *Eur J Cancer* 1996; 32A: 1668–1673.
  17. Giles MH, Coventry BJ. Isolated limb infusion chemotherapy for melanoma: an overview of early experience at the Adelaide Melanoma Unit. *Cancer Manag Res* 2013; 5: 243–249.
  18. John HE, Mahaffey PJ. Laser ablation and cryotherapy of melanoma metastases. *J Surg Oncol* 2014; 109: 296–300.
  19. Bouchlaka MN, Skisel GD, Wilkins D, Maverakis E, Monjazeb AM, Fung M, et al. Mechanical disruption of tumors by iron particles and magnetic field application results in increased anti-tumor immune responses. *PLoS One* 2012; 7: e48049.
  20. Delaney G, Barton M, Jacob S. Estimation of an optimal radiotherapy utilization rate for melanoma: a review of the evidence. *Cancer* 2004; 100: 1293–1301.
  21. Olivier KR, Schild SE, Morris CG, Brown PD, Markovic SN. A higher radiotherapy dose is associated with more durable palliation and longer survival in patients with metastatic melanoma. *Cancer* 2007; 110: 1791–1795.
  22. Demaria S, Ng B, Devitt ML, Babb JS, Kawashima N, Liebes L, et al. Ionizing radiation inhibition of distant untreated tumors (abscopal effect) is immune mediated. *Int J Radiat Oncol Biol Phys* 2004; 58: 862–870.
  23. Seung SK, Curti BD, Crittenden M, Walker E, Coffey T, Siebert JC, et al. Phase 1 study of stereotactic body radiotherapy and interleukin-2 – tumor and immunological responses. *Sci Transl Med* 2012; 4: 137ra174.
  24. Davies H, Bignell G, Cox C, Stephens P, Edkins S, Clegg S, et al. Mutations of the BRAF gene in human cancer. *Nature* 2002; 417: 949–954.
  25. Flaherty K, Puzanov I, Kim K, Ribas A, McArthur G, Sosman J, et al. Inhibition of mutated, activated BRAF in metastatic melanoma. *N Engl J Med* 2010; 363: 809–819.
  26. Ribas A, Flaherty KT. BRAF targeted therapy changes the treatment paradigm in melanoma. *Nat Rev Clin Oncol* 2011; 8: 426–433.
  27. Hauschild A, Grob JJ, Demidov LV, Jouary T, Gutzmer R, Millward M, et al. Dabrafenib in BRAF-mutated metastatic melanoma: a multicentre, open-label, phase 3 randomised controlled trial. *Lancet* 2012; 380: 358–365.
  28. Chapman P, Hauschild A, Robert C, Haanen J, Ascierto P, Larkin J, et al. Improved survival with vemurafenib in melanoma with BRAF V600E mutation. *N Engl J Med* 2011; 364: 2507–2516.
  29. Alcala AM, Flaherty KT. BRAF inhibitors for the treatment of metastatic melanoma: clinical trials and mechanisms of resistance. *Clin Cancer Res* 2012; 18: 33–39.
  30. Trunzer K, Pavlick AC, Schuchter L, Gonzalez R, McArthur GA, Hutson TE, et al. Pharmacodynamic effects and mechanisms of resistance to vemurafenib in patients with metastatic melanoma. *J Clin Oncol* 2013; 31: 1767–1774.
  31. Wilmott JS, Tembe V, Howle JR, Sharma R, Thompson JF, Rizos H, et al. Intratumoral molecular heterogeneity in a BRAF-mutant, BRAF inhibitor-resistant melanoma: a case illustrating the challenges for personalized medicine. *Mol Cancer Ther* 2012; 11: 2704–2708.
  32. Shi H, Moriceau G, Kong X, Koya RC, Nazarian R, Pupo GM, et al. Preexisting MEK1 exon 3 mutations in V600E/KBRAF melanomas do not confer resistance to BRAF inhibitors. *Cancer Discov* 2012; 2: 414–424.
  33. Lo RS. Receptor tyrosine kinases in cancer escape from BRAF inhibitors. *Cell Res* 2012; 22: 945–947.
  34. Flaherty K, Robert C, Hersey P, Nathan P, Garbe C, Milhem M, et al. Improved survival with MEK inhibition in BRAF-mutated melanoma. *N Engl J Med* 2012; 367: 107–114.
  35. Yamamoto T, Ueta E, Osaki T. Apoptosis induction by interleukin-2-activated cytotoxic lymphocytes in a squamous cell carcinoma cell line and Daudi cells – involvement of reactive oxygen species-dependent cytochrome c and reactive oxygen species-independent apoptosis-inducing factors. *Immunology* 2003; 110: 217–224.
  36. Atkins MB, Lotze MT, Dutcher JP, Fisher RI, Weiss G, Margolin K, et al. High-dose recombinant interleukin 2 therapy for patients with metastatic melanoma: analysis of 270 patients treated between 1985 and 1993. *J Clin Oncol* 1999; 17: 2105–2116.
  37. Green DS, Bodman-Smith MD, Dalgleish AG, Fischer

- MD. Phase I/II study of topical imiquimod and intralesional interleukin-2 in the treatment of accessible metastases in malignant melanoma. *Br J Dermatol* 2007; 156: 337–345.
38. Weide B, Derhovanessian E, Pflugfelder A, Eigentler TK, Radny P, Zelba H, et al. High response rate after intratumoral treatment with interleukin-2: results from a phase 2 study in 51 patients with metastasized melanoma. *Cancer* 2010; 116: 4139–4146.
  39. Radny P, Caroli UM, Bauer J, Paul T, Schlegel C, Eigentler TK, et al. Phase II trial of intralesional therapy with interleukin-2 in soft-tissue melanoma metastases. *Br J Cancer* 2003; 89: 1620–1626.
  40. Boyd KU, Wehrli BM, Temple CL. Intra-lesional interleukin-2 for the treatment of in-transit melanoma. *J Surg Oncol* 2011; 104: 711–717.
  41. Garcia M, Ono Y, Martinez S, Chen S, Goodarzi H, Phan T, et al. Complete regression of subcutaneous and cutaneous metastatic melanoma with high-dose intralesional interleukin 2 in combination with topical imiquimod and retinoid cream. *Melanoma Res* 2011; 21: 235–243.
  42. Wei S, Kryczek I, Edwards RP, Zou L, Szeliga W, Banerjee M, et al. Interleukin-2 administration alters the CD4+FOXP3+ T-cell pool and tumor trafficking in patients with ovarian carcinoma. *Cancer Res* 2007; 67: 7487–7494.
  43. Koreth J, Matsuoka K, Kim HT, McDonough SM, Bindra B, Alyea EP, 3rd, et al. Interleukin-2 and regulatory T cells in graft-versus-host disease. *N Engl J Med* 2011; 365: 2055–2066.
  44. Green D, Dalglish A, Belonwu N, Fischer M, Bodman-Smith M. Topical imiquimod and intralesional interleukin-2 increase activated lymphocytes and restore the Th1/Th2 balance in patients with metastatic melanoma. *Br J Dermatol* 2008; 159: 606–614.
  45. Balch CM, Soong SJ, Smith T, Ross MI, Urist MM, Karakousis CP, et al. Long-term results of a prospective surgical trial comparing 2 cm vs. 4 cm excision margins for 740 patients with 1–4 mm melanomas. *Ann Surg Oncol* 2001; 8: 101–108.
  46. Dillman R, O'Connor A, Simpson L, Barth N, VanderMolen L, Vanderplas P. Does continuous-infusion interleukin-2 increase survival in metastatic melanoma? *Am J Clin Oncol* 2003; 26: 141–145.
  47. Hemmi H, Kaisho T, Takeuchi O, Sato S, Sanjo H, Hoshino K, et al. Small anti-viral compounds activate immune cells via the TLR7 MyD88-dependent signaling pathway. *Nature Immunol* 2002; 3: 196–200.
  48. Gorden KB, Gorski KS, Gibson SJ, Kedl RM, Kieper WC, Qiu X, et al. Synthetic TLR agonists reveal functional differences between human TLR7 and TLR8. *J Immunol* 2005; 174: 1259–1268.
  49. Beutner KR, Geisse JK, Helman D, Fox TL, Ginkel A, Owens ML. Therapeutic response of basal cell carcinoma to the immune response modifier imiquimod 5% cream. *J Am Acad Dermatol* 1999; 41: 1002–1007.
  50. Mackenzie-Wood A, Kossard S, de Launey J, Wilkinson B, Owens ML. Imiquimod 5% cream in the treatment of Bowen's disease. *J Am Acad Dermatol* 2001; 44: 462–470.
  51. Edwards L, Ferenczy A, Eron L, Baker D, Owens ML, Fox TL, et al. Self-administered topical 5% imiquimod cream for external anogenital warts. HPV Study Group. *Human PapillomaVirus. Arch Dermatol* 1998; 134: 25–30.
  52. Suchin KR, Junkins-Hopkins JM, Rook AH. Treatment of stage IA cutaneous T-Cell lymphoma with topical application of the immune response modifier imiquimod. *Arch Dermatol* 2002; 138: 1137–1139.
  53. Deeths MJ, Chapman JT, Dellavalle RP, Zeng C, Aeling JL. Treatment of patch and plaque stage mycosis fungoides with imiquimod 5% cream. *J Am Acad Dermatol* 2005; 52: 275–280.
  54. Zampogna JC, Flowers FP, Roth WI, Hassenein AM. Treatment of primary limited cutaneous extramammary Paget's disease with topical imiquimod monotherapy: two case reports. *J Am Acad Dermatol* 2002; 47: S229–235.
  55. Ahmed I, Berth-Jones J. Imiquimod: a novel treatment for lentigo maligna. *Br J Dermatol* 2000; 143: 843–845.
  56. Steinmann A, Funk JO, Schuler G, von den Driesch P. Topical imiquimod treatment of a cutaneous melanoma metastasis. *J Am Acad Dermatol* 2000; 43: 555–556.
  57. Naylor MF, Crowson N, Kuwahara R, Teague K, Garcia C, Mackinnis C, et al. Treatment of lentigo maligna with topical imiquimod. *Br J Dermatol* 2003; Suppl 66: 66–70.
  58. Bong AB, Bonnekoh B, Franke I, Schon MP, Ulrich J, Gollnick H. Imiquimod, a topical immune response modifier, in the treatment of cutaneous metastases of malignant melanoma. *Dermatology* 2002; 205: 135–138.
  59. Turza K, Dengel LT, Harris RC, Patterson JW, White K, Grosh WW, et al. Effectiveness of imiquimod limited to dermal melanoma metastases, with simultaneous resistance of subcutaneous metastasis. *J Cutan Pathol* 2009; 37: 94–98.
  60. Schon MP, Wienrich BG, Drewniak C, Bong AB, Eberle J, Geilen CC, et al. Death receptor-independent apoptosis in malignant melanoma induced by the small-molecule immune response modifier imiquimod. *J Invest Dermatol* 2004; 122: 1266–1276.
  61. Suzuki H, Wang B, Shivji GM, Toto P, Amerio P, Tomai MA, et al. Imiquimod, a topical immune response modifier, induces migration of Langerhans cells. *J Invest Dermatol* 2000; 114: 135–141.
  62. Burns RP, Jr., Ferbel B, Tomai M, Miller R, Gaspari AA. The imidazoquinolines, imiquimod and R-848, induce functional, but not phenotypic, maturation of human epidermal Langerhans' cells. *Clin Immunol* 2000; 94: 13–23.
  63. Gibson SJ, Lindh JM, Riter TR, Gleason RM, Rogers LM, Fuller AE, et al. Plasmacytoid dendritic cells produce cytokines and mature in response to the TLR7 agonists, imiquimod and resiquimod. *Cell Immunol* 2002; 218: 74–86.
  64. Dusza SW, Delgado R, Busam KJ, Marghoob AA, Halpern AC. Treatment of dysplastic nevi with 5% imiquimod cream, a pilot study. *J Drugs Dermatol* 2006; 5: 56–62.
  65. Proctor JW, Zidar B, Pomerantz M, Yamamura Y, Eng CP, Woodside D. Anaphylactic reaction to intralesional B.C.G. *Lancet* 1978; 2: 162.
  66. Moff SL, Corey GR, Gottfredsson M. Distant cutaneous granulomas after bacille Calmette-Guerin immunotherapy for malignant melanoma: case for direct infection. *Clin Infect Dis* 1999; 29: 1569–1570.
  67. Kolmel KF, Grange JM, Krone B, Mastrangelo G, Rossi CR, Henz BM, et al. Prior immunisation of patients with malignant melanoma with vaccinia or BCG is associated with better survival. An European Organization for Research and Treatment of Cancer cohort study on 542 patients. *Eur J Cancer* 2005; 41: 118–125.
  68. Krone B, Kolmel KF, Henz BM, Grange JM. Protection against melanoma by vaccination with Bacille Calmette-Guerin (BCG) and/or vaccinia: an epidemiology-based hypothesis on the nature of a melanoma risk factor and its immunological control. *Eur J Cancer* 2005; 41: 104–117.
  69. Theofilopoulos AN, Baccala R, Beutler B, Kono DH. Type I interferons (alpha/beta) in immunity and autoimmunity. *Ann Rev Immunol* 2005; 23: 307–336.
  70. Werdin F, Tennenhaus M, Schaller HE, Rennekampff HO.

- Evidence-based management strategies for treatment of chronic wounds. *Eplasty* 2009; 4: e19.
71. Pirard D, Heenen M, Melot C, Vereecken P. Interferon alpha as adjuvant postsurgical treatment of melanoma: a meta-analysis. *Dermatology* 2004; 208: 43–48.
  72. Wheatley K, Ives N, Hancock B, Gore M, Eggermont A, Suci S. Does adjuvant interferon-alpha for high-risk melanoma provide a worthwhile benefit? A meta-analysis of the randomised trials. *Cancer Treat Rev* 2003; 29: 241–252.
  73. Garbe C, Radny P, Linse R, Dummer R, Gutzmer R, Ulrich J, et al. Adjuvant low-dose interferon {alpha}2a with or without dacarbazine compared with surgery alone: a prospective-randomized phase III DeCOG trial in melanoma patients with regional lymph node metastasis. *Ann Oncol* 2008; 19: 1195–1201.
  74. Eggermont AM, Suci S, Santinami M, Testori A, Kruit WH, Marsden J, et al. Adjuvant therapy with pegylated interferon alfa-2b versus observation alone in resected stage III melanoma: final results of EORTC 18991, a randomised phase III trial. *Lancet* 2008; 372: 117–126.
  75. Mocellin S, Pasquali S, Rossi CR, Nitti D. Interferon alpha adjuvant therapy in patients with high-risk melanoma: a systematic review and meta-analysis. *J Natl Cancer Inst* 2010; 102: 493–501.
  76. Eggermont AM, Suci S, Testori A, Kruit WH, Marsden J, Punt CJ, et al. Ulceration and stage are predictive of interferon efficacy in melanoma: results of the phase III adjuvant trials EORTC 18952 and EORTC 18991. *Eur J Cancer* 2012; 48: 218–225.
  77. Turner ML, Moshell AN, Corbett DW, Stern JB, Roth MJ, DiGiovanna J, et al. Clearing of melanoma in situ with intralesional interferon alfa in a patient with xeroderma pigmentosum. *Arch Dermatol* 1994; 130: 1491–1494.
  78. Cornejo P, Vanaclocha F, Polimon I, Del Rio R. Intralesional interferon treatment of lentigo maligna. *Arch Dermatol* 2000; 136: 428–430.
  79. Carucci JA, Leffell DJ. Intralesional interferon alfa for treatment of recurrent lentigo maligna of the eyelid in a patient with primary acquired melanosis. *Arch Dermatol* 2000; 136: 1415–1416.
  80. Ulmer A, Metzger S, Fierlbeck G. Successful palliation of stenosing anorectal melanoma by intratumoral injections with natural interferon-beta. *Melanoma Res* 2002; 12: 395–398.
  81. Rapprich H, Hagedorn M. Intralesional therapy of metastatic spreading melanoma with beta-interferon. *J Dtsch Dermatol Ges* 2006; 4: 743–746.
  82. Paul E, Muller I, Renner H, Bodeker RH, Cochran AJ. Treatment of locoregional metastases of malignant melanomas with radiotherapy and intralesional beta-interferon injection. *Melanoma Res* 2003; 13: 611–617.
  83. Kawada K, Kawano T, Nagai K, Nishikage T, Nakajima Y, Tokairin Y, et al. Local injection of interferon beta in malignant melanoma of the esophagus as adjuvant of systemic pre- and postoperative DAV chemotherapy: case report with 7 years of long-term survival. *Gastrointest Endosc* 2007; 66: 408–410.
  84. Fujimura T, Okuyama R, Ohtani T, Ito Y, Haga T, Hashimoto A, et al. Perilesional treatment of metastatic melanoma with interferon-beta. *Clin Exp Dermatol* 2009; 34: 793–799.
  85. Chung MH, Gupta RK, Hsueh E, Essner R, Ye W, Yee R, et al. Humoral immune response to a therapeutic polyvalent cancer vaccine after complete resection of thick primary melanoma and sentinel lymphadenectomy. *J Clin Oncol* 2003; 21: 313–319.
  86. Schwartzentruber DJ, Lawson DH, Richards JM, Conry RM, Miller DM, Treisman J, et al. gp100 peptide vaccine and interleukin-2 in patients with advanced melanoma. *N Engl J Med* 2011; 364: 2119–2127.
  87. Whiteside TL, Schuler P, Schilling B. Induced and natural regulatory T cells in human cancer. *Expert Opin Biol Ther* 2012; 12: 1383–1397.
  88. Carreno BM, Becker-Hapak M, Huang A, Chan M, Alyasiry A, Lie WR, et al. IL-12p70-producing patient DC vaccine elicits Tc1-polarized immunity. *J Clin Inv* 2013; 123: 3383–3394.
  89. Sercarz EE, Maverakis E. Mhc-guided processing: binding of large antigen fragments. *Nat Rev Immunol* 2003; 3: 621–629.
  90. Liu BL, Robinson M, Han ZQ, al. e. ICP34.5 deleted herpes simplex virus with enhanced oncolytic, immune stimulating, and anti-tumour properties. *Gene Ther* 2003; 10: 292–303.
  91. Toda M, Martuza RL, Rabkin SD. Tumor growth inhibition by intratumoral inoculation of defective herpes simplex virus vectors expressing granulocyte-macrophage colony-stimulating factor. *Mol Ther* 2000; 2: 324–329.
  92. Kaufman HL, Kim DW, DeRaffele G, Mitcham J, Coffin RS, Kim-Schulze S. Local and distant immunity induced by intralésional vaccination with an oncolytic herpes virus encoding GM-CSF in patients with stage IIIC and IV melanoma. *Ann Surg Oncol* 2010; 17: 718–730.
  93. Senzer NN, Kaufman HL, Amatruda T, al. e. Phase II clinical trial with a second generation, GM-CSF encoding, oncolytic herpesvirus in unresectable metastatic melanoma. *J Clin Oncol* 2008; 26: abstr 9008.
  94. Kaufman HL, Bines SD. OPTIM trial: a Phase III trial of an oncolytic herpes virus encoding GM-CSF for unresectable stage III or IV melanoma. *Future Oncol* 2010; 6: 941–949.
  95. Barth RJJ, Mule JJ, Spiess PJ, al. e. Unique murine tumor-associated antigens identified by tumor infiltrating lymphocytes. *J Immunol* 1990; 144: 1531–1537.
  96. Barth RJJ, Mule JJ, Spiess PJ, al. e. Interferon gamma and tumor necrosis factor have a role in tumor regressions mediated by murine CD8+ tumor-infiltrating lymphocytes. *J Exp Med* 1991; 173: 647–658.
  97. Rosenberg SA, Spiess P, Lafreniere R. A new approach to the adoptive immunotherapy of cancer with tumor-infiltrating lymphocytes. *Science* 1986; 233: 1318–1321.
  98. Spiess PJ, Yang J, Rosenberg SA. In vivo antitumor activity of tumor-infiltrating lymphocytes expanded in recombinant interleukin-2. *J Nat Cancer Inst* 1987; 79: 1067–1075.
  99. Yang JC, Perry-Lalley D, Rosenberg SA. An improved method for growing murine tumor-infiltrating lymphocytes with an in vivo antihumor activity. *J Biol Response Mod* 1990; 9: 149–159.
  100. Rosenberg S, Yannelli J, Yang J, STopalian S, Schwartzentruber D, Weber J, et al. Treatment of patients with metastatic melanoma with autologous tumor-infiltrating lymphocytes and interleukin 2. *J Nat Cancer Inst* 1994; 86: 1159–1166.
  101. Dudley M, Wunderlich J, Yang J, Sherry R, Topalian S, Restifo N, et al. Adoptive cell transfer therapy following non-myeloblastic but lymphodepleting chemotherapy for the treatment of patients with refractory metastatic melanoma. *J Clin Oncol* 2005; 23: 2346–2357.
  102. Rosenberg S, Yang J, Sherry R, Kammula U, Hughes M, Phan G, et al. Durable complete responses in heavily pretreated patients with metastatic melanoma using T cell transfer immunotherapy. *Clin Cancer Res* 2011; 17:

- 4550–4557.
103. Morgan R, Dudley M, Wunderlich J, Hughes M, Yang J, Sherry R, et al. Cancer regression in patients after transfer of genetically engineered lymphocytes. *Science* 2006; 314: 126–129.
  104. Ribas A, Camacho LH, Lopez-Berestein G, Pavlov D, Bulanagui CA, Millham R, et al. Antitumor activity in melanoma and anti-self responses in a phase I trial with the anti-cytotoxic T lymphocyte-associated antigen 4 monoclonal antibody CP-675,206. *J Clin Oncol* 2005; 23: 8968–8977.
  105. Camacho LH, Antonia S, Sosman J, Kirkwood JM, Gajewski TF, Redman B, et al. Phase I/II trial of tremelimumab in patients with metastatic melanoma. *J Clin Oncol* 2009; 27: 1075–1081.
  106. Bhatia S, Tykodi SS, Thompson JA. Treatment of metastatic melanoma: an overview. *Oncology (Williston Park)* 2009; 23: 488–496.
  107. Hodi FS, Mihm MC, Soiffer RJ, Haluska FG, Butler M, Seiden MV, et al. Biologic activity of cytotoxic T lymphocyte-associated antigen 4 antibody blockade in previously vaccinated metastatic melanoma and ovarian carcinoma patients. *Proc Natl Acad Sci USA* 2003; 100: 4712–4717.
  108. Weber J. Overcoming immunologic tolerance to melanoma: targeting CTLA-4 with ipilimumab (MDX-010). *Oncologist* 2008; 13 Suppl 4: 16–25.
  109. Peggs KS, Quezada SA, Korman AJ, Allison JP. Principles and use of anti-CTLA4 antibody in human cancer immunotherapy. *Curr Opin Immunol* 2006; 18: 206–213.
  110. Attia P, Phan GQ, Maker AV, Robinson MR, Quezada MM, Yang JC, et al. Autoimmunity correlates with tumor regression in patients with metastatic melanoma treated with anti-cytotoxic T-lymphocyte antigen-4. *J Clin Oncol* 2005; 23: 6043–6053.
  111. Ribas A, Kefford R, Marshall MA, Punt CJ, Haanen JB, Marmol M, et al. Phase III randomized clinical trial comparing tremelimumab with standard-of-care chemotherapy in patients with advanced melanoma. *J Clin Oncol* 2013; 31: 616–622.
  112. Hodi F, O'Day S, McDermott D, Weber R, Sosman J, Haanen J, et al. Improved survival with ipilimumab in patients with metastatic melanoma. *N Engl J Med* 2010; 363: 711–723.
  113. Robert C, Thomas L, Bondarenko I, O'Day S, Weber J, Garbe C, et al. Ipilimumab plus dacarbazine for previously untreated metastatic melanoma. *N Engl J Med* 2011; 364: 2517–2526.
  114. Sarnaik AA, Yu B, Yu D, Morelli D, Hall M, Bogle D, et al. Extended dose ipilimumab with a peptide vaccine: immune correlates associated with clinical benefit in patients with resected high-risk stage IIIc/IV melanoma. *Clin Cancer Res* 2011; 17: 896–906.
  115. Prieto PA, Yang JC, Sherry RM, Hughes MS, Kammula US, White DE, et al. CTLA-4 blockade with ipilimumab: long-term follow-up of 177 patients with metastatic melanoma. *Clin Cancer Res* 2012; 18: 2039–2047.
  116. Wolchok JD, Kluger H, Callahan MK, Postow MA, Rizvi NA, Lesokhin AM, et al. Nivolumab plus ipilimumab in advanced melanoma. *N Engl J Med* 2013; 369: 122–133.
  117. Robert C, Ribas A, Wolchok JD, Hodi FS, Hamid O, Kefford R, et al. Anti-programmed-death-receptor-1 treatment with pembrolizumab in ipilimumab-refractory advanced melanoma: a randomised dose-comparison cohort of a phase 1 trial. *Lancet* 2014; 384: 1109–1117.
  118. Hamid O, Robert C, Daud A, Hodi FS, Hwu WJ, Kefford R, et al. Safety and tumor responses with lambrolizumab (anti-PD-1) in melanoma. *N Engl J Med* 2013; 369: 134–144.