Supplementary material to article by A. T. Goldstein et al. "Safety and Efficacy of Human Fibroblast Lysate Cream for Vulvar Lichen Sclerosus: A Randomized Placebo-Controlled Trial"



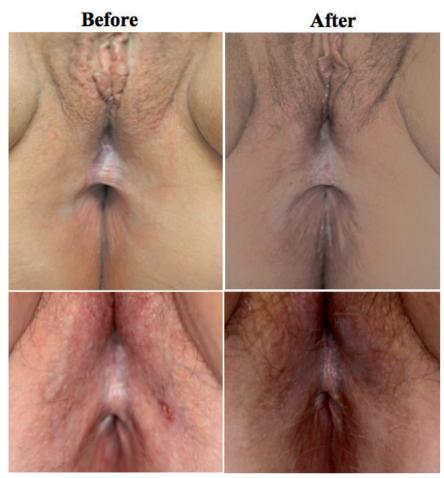

*Fig. S1.* Example of a clinical photography of 2 subjects before (after screening) and after the 12-week treatment period with the active cream illustrating the significantly improved clinical signs for vulvar lichen sclerosus.