Supplementary material to article by S. Ciccone et al. "Cushing's Syndrome in a 6-month-old Boy: A Rare Side-effect due to Inadequate use of Topical Corticosteroids"

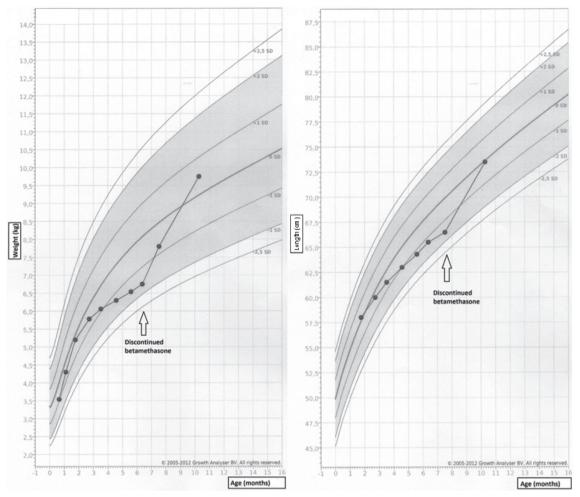

*Fig. S1.* Growth failure in Cushing's syndrome. Characteristic growth failure is evident on observing the patient's weight and length longitudinal growth curves.