Supplementary material to article by S. Shimizu et al. "Kindler Syndrome with Severe Intestinal Involvement: A 31-year Follow-up"

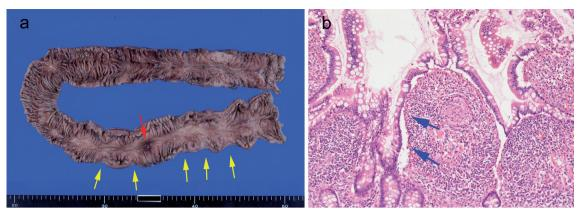

*Fig. S1.* The gut preparation of the terminal ileum which underwent emergency resection due to bowel perforation at 26 years of age. The perforation site and several strictures of the ileum are indicated by a red arrow and yellow arrows, respectively (a). H&E staining of the ileum. Epithelial detachment of the mucosa (blue arrows) and inflammatory infiltrates in the lamina propria are shown (b).