Supplementary material to article by T. Ito et al. "Dermoscopic Features of Plasma Cell Cheilitis and Actinic Cheilitis"



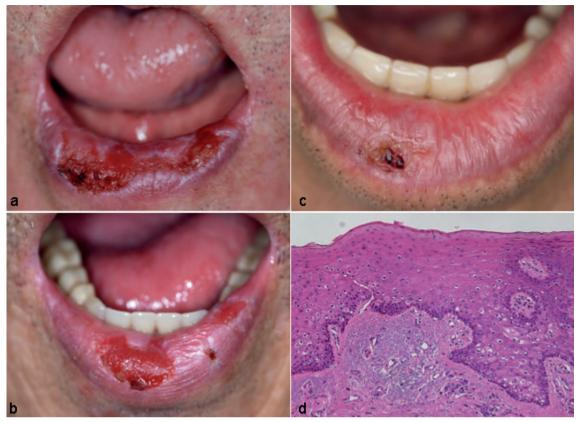

*Fig. S2.* Clinical manifestations of AC cases 1, 2, and 3 (a–c). Segregation of atypical keratinocytes was restricted to the lower two-thirds of the epithelium (d, Haematoxylin & Eosin, magnification × 100). Hyperkeratosis, parakeratosis, and acanthosis were observed.