Supplementary material to article by A. Suma et al. "Two Cases of Idiopathic Pure Sudomotor Failure Responding to Oral Antihistamine with Sweating Activities"

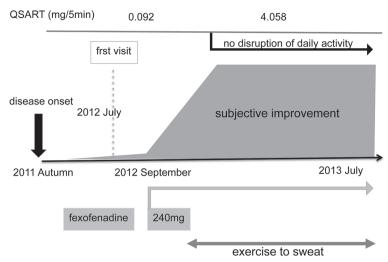

Fig. S2. Clinical course of Case 2. QSART: quantitative sudomotor axon reflex test.