Supplementary material to article by C. Cortelazzi, et al. "An Approach to Th9 Cells in the Skin"

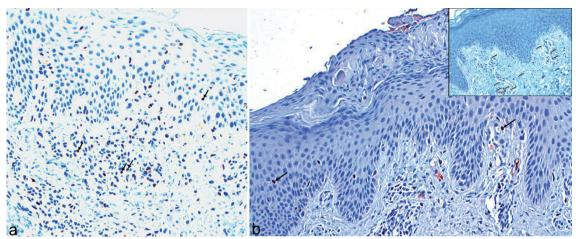

Fig. S1. (a) Scattered cells in the mainly lymphocytic infiltrate of a psoriasis plaque show brown nuclear staining for PU.1 (*arrows*) ( $\times$ 20). (b) Only 2 lymphocytes (*arrows*) in allergic contact dermatitis (ACD) show brown nuclear staining for PU.1 (magnification  $\times$ 20). *Inset*: Numerous cells infiltrating a serial ACD section are labelled for CD3 (*arrows*) ( $\times$ 40).