



*Fig. S1.* Hyperkeratotic streaks and thickened macerated skin in a patient with linear epidermolytic ichthyosis (patient VIII).

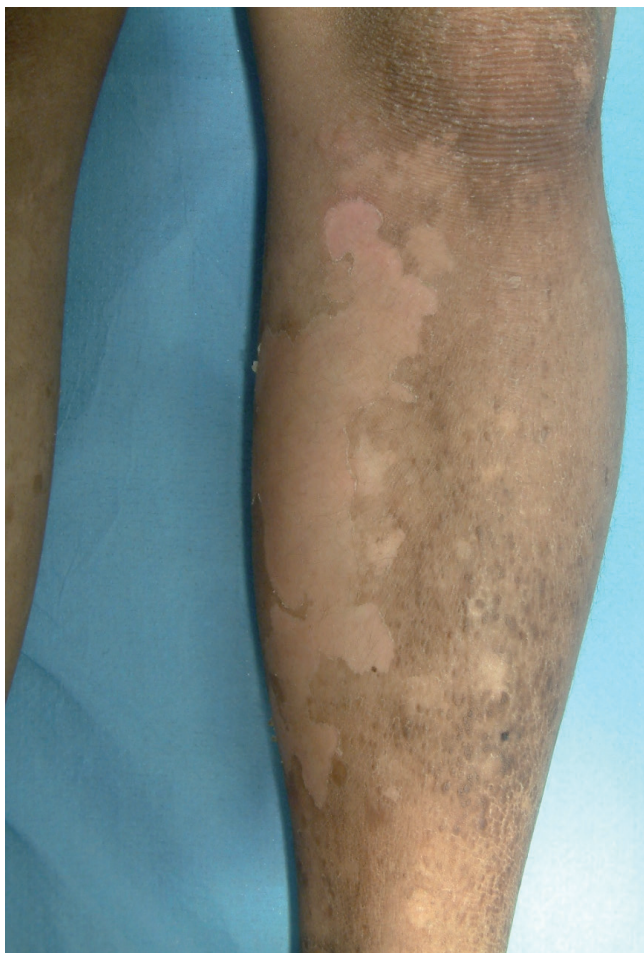

Fig. S2. Superficial peeling in a patient with ichthyosis bullosa of Siemens (patient XVI).



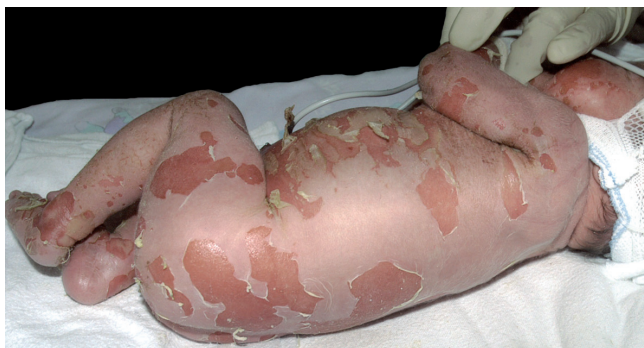

*Fig. S3.* Erythroderma, blistering and denuded skin areas in a newborn with epidermolytic ichthyosis (patient XII).



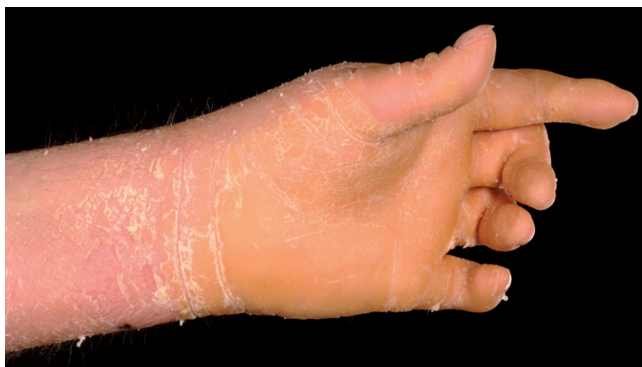

Fig. S4. Severe palmoplantar keratoderma with contractures (patient XV).