Supplementary material to article by A. Gånemo et al. "Oral Alitretinoin in Congenital Ichthyosis: A Pilot Study Shows Variable Effects and a Risk of Central Hypothyroidism"



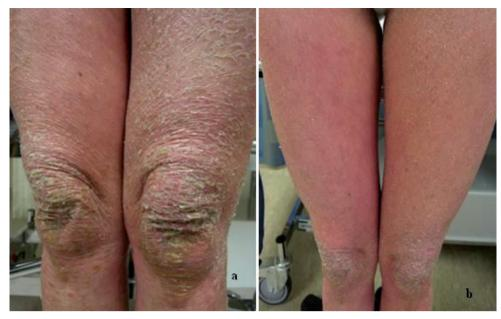

Fig. S1. A 40-year-old woman with lamellar ichthyosis, (a) before, and (b) after 3 months of treatment with alitretinoin (pat. no. 3).